## MI Heart Leads

Type	Artery	Indicative	Reciprocal	Complications
Inferior *Dextrocardiogram	RCA	II, III, AVF	I, aVL, V5, V6	SB, AV Block, papillary rupture, n/v, hiccups
Anterior	LAD	V1, V2, V3, V4	II, III, aVF	BBB, 2°HB, 3°HB, HF, shock, VSD
Lateral	LCX, LAD	I, aVL, V5, V6	II, III, aVF	SB, AV block, papillary muscle
Apical	LAD, RCA, LCX	V5, V6	I, III, aVF	SB, AV block, papillary muscle rupture
Posterior	RCA, LCX	None	V1, V2	AV block, brady
Anterior/Lateral	LAD, CX	V1, V2, V3, V4, V5, V6	II, III, aVF	AV block, brady



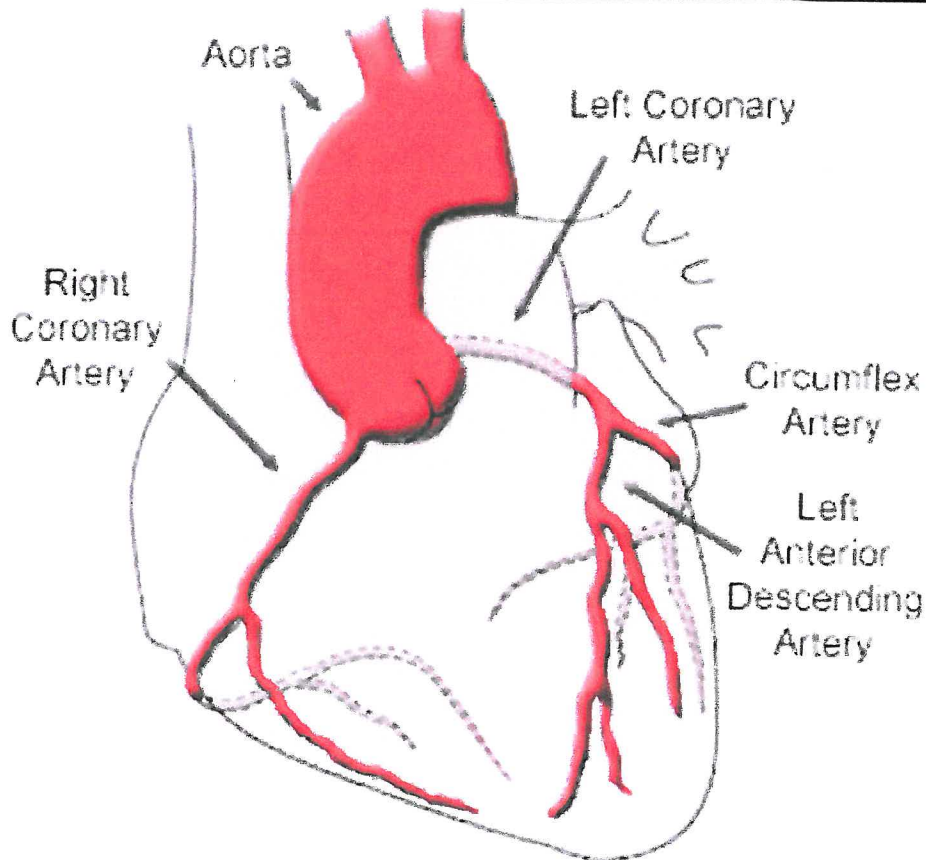

[hemiracleblog-syahrir.blogspot.com](http://hemiracleblog-syahrir.blogspot.com)



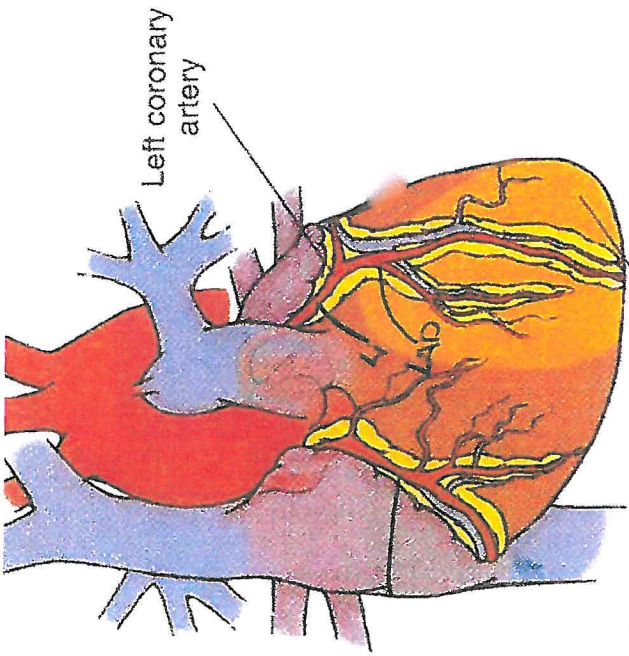

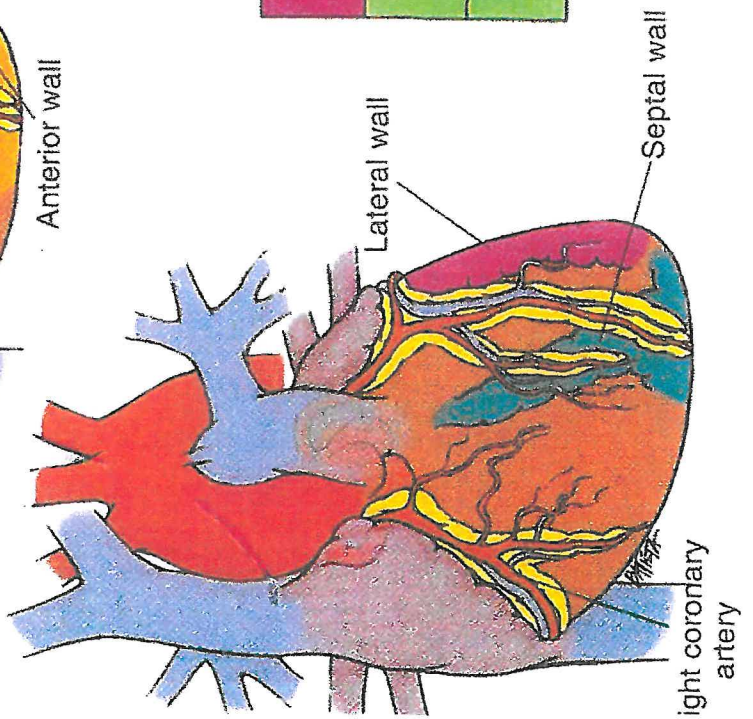

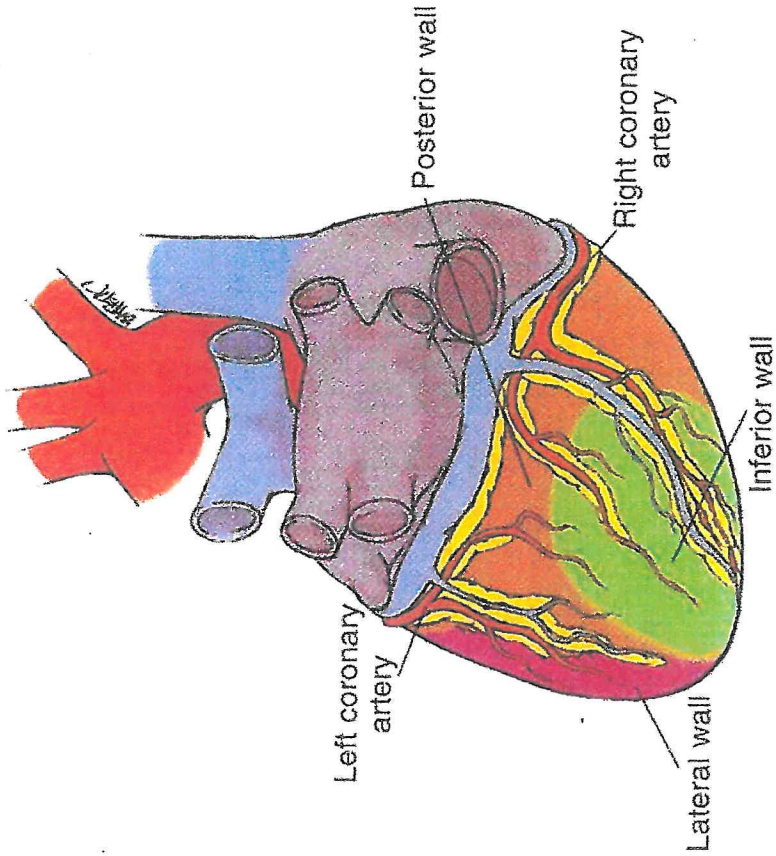

I	AVR	V1	V4
II	AVL	V2	V5
III	AVF	V3	V6

Anterior: V<sub>3</sub>, V<sub>4</sub>  
 Septal: V<sub>1</sub>, V<sub>2</sub>  
 Inferior: II, III, AVF  
 Lateral: I, AVL, V<sub>5</sub>, V<sub>6</sub>